

Interesting Case Series

Accessory Breast Tissue

**Priti P. Patel, MD, Ahmed M. S. Ibrahim, MD, Jacob Zhang, John T. Nguyen, MD,
Samuel J. Lin, MD, and Bernard T. Lee, MD, MBA**

Beth Israel Deaconess Medical Center/Harvard Medical School, Brookline Avenue, Boston, MA

Correspondence: blee3@bidmc.harvard.edu



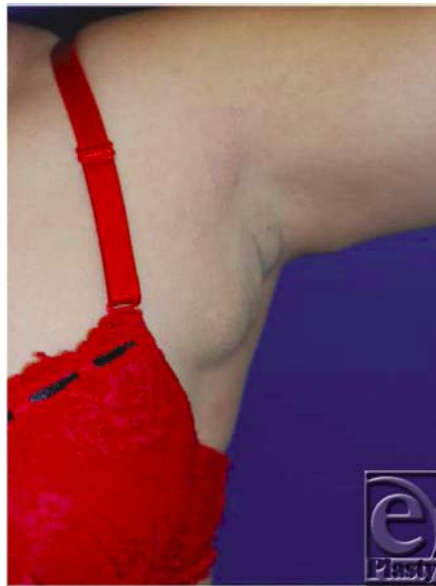

DESCRIPTION

A 36-year-old woman presents with significant pain and swelling over the left axillary area, which she reports worsened over the last 3 years. The tenderness becomes more prominent with her menstrual cycle. The patient denies any other changes in her breast.

NEXT