

## Interesting Case Series

### *Accessory Breast Tissue*

**Priti P. Patel, MD, Ahmed M. S. Ibrahim, MD, Jacob Zhang, John T. Nguyen, MD,  
Samuel J. Lin, MD, and Bernard T. Lee, MD, MBA**

Beth Israel Deaconess Medical Center/Harvard Medical School, Brookline Avenue, Boston, MA

Correspondence: [blee3@bidmc.harvard.edu](mailto:blee3@bidmc.harvard.edu)



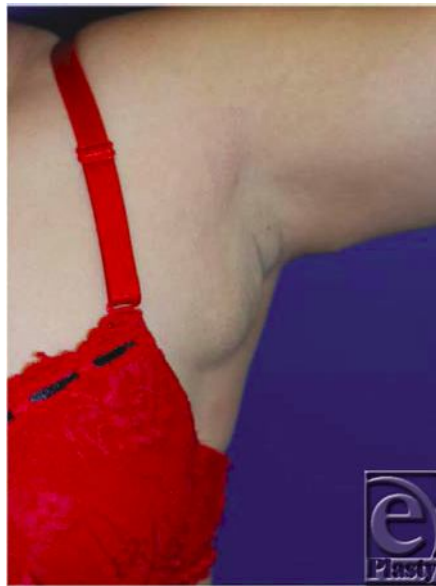

#### **DESCRIPTION**

A 36-year-old woman presents with significant pain and swelling over the left axillary area, which she reports worsened over the last 3 years. The tenderness becomes more prominent with her menstrual cycle. The patient denies any other changes in her breast.

NEXT